

CLINICAL EVIDENCE

SUPERFICIAL PYODERMA

Vexoderm
Gel+

1st Vexoderm

Clinical Cases Contest

Elvis

Guinea Pig. 3 years old.

Previous treatment

No previous pathologies.

Vexoderm Gel+ treatment

Application of Vexoderm Gel+ every 8 hours by the owner.

Dr.ssa Valentina Casu - DVM, MSc

BEGINNING



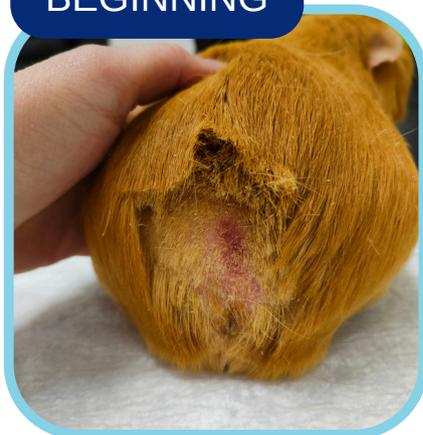

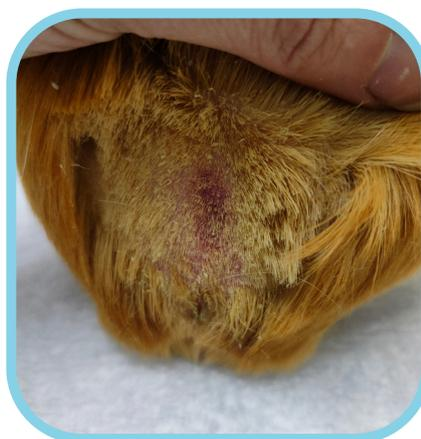

Disinfection of the skin with chlorhexidine 2% is performed during the examination following Graham's Test and skin scraping.

WEEK 5



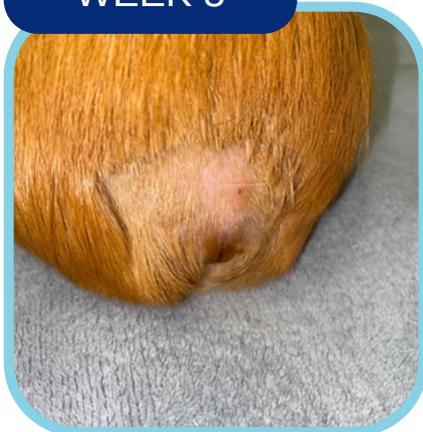

Household cleansing twice a day in physiological saline is prescribed before applying Vexoderm Gel+, oral vitamin C and a vegetable-derived essential fatty acid supplement.

WEEK 6



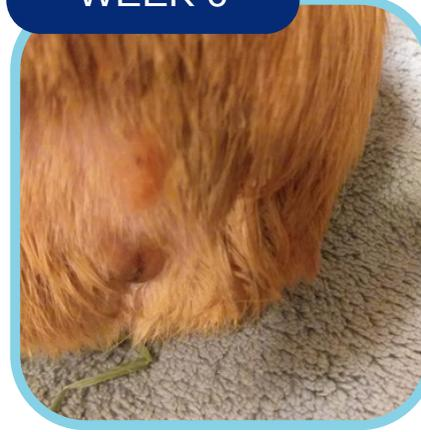

Vexoderm Gel+ application twice a day in combination with the previously mentioned supplements.



artinvet



vexoderm