

CLINICAL EVIDENCE

INJURY AFTER REMOVAL OF CYSTS

Vexoderm
Gel+

1st Vexoderm

Clinical Cases Contest

Ussellina

Red mosaic canary. 3 years old.

Previous treatment

Previous feather cyst removal surgery.

Treatment with Vexoderm Gel+

A layer of Vexoderm Gel+ was applied 3 times a day for 2 weeks. After considerable reduction of the wound Vexoderm Gel+ is applied twice a day until complete healing.

Dott. Salvatore Ronsisvalle, DMV GPCert(ExAP)

BEGINNING



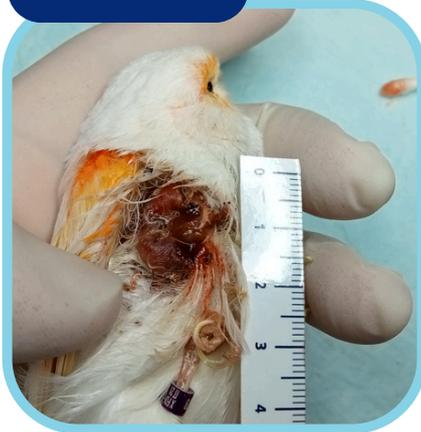

After the removal of abundant keratinous material, surgical curettage was performed, and the very dilated follicles were cleaned with slight bleeding.

WEEK 1



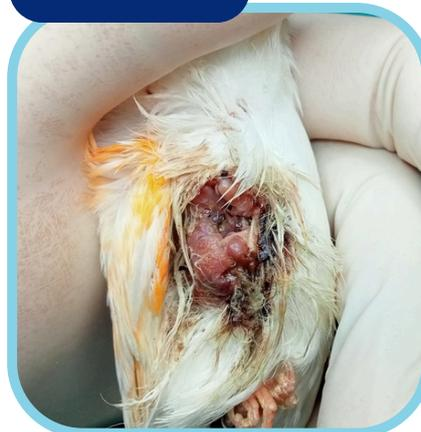

After cleaning, a light layer of Vexoderm Gel+ is applied 3 times a day.

WEEK 1,5



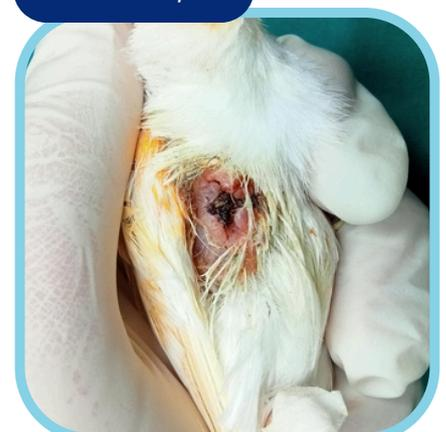

The wound appears reduced. After cleaning, a light layer of Vexoderm Gel+ is applied 3 times a day.

WEEK 2



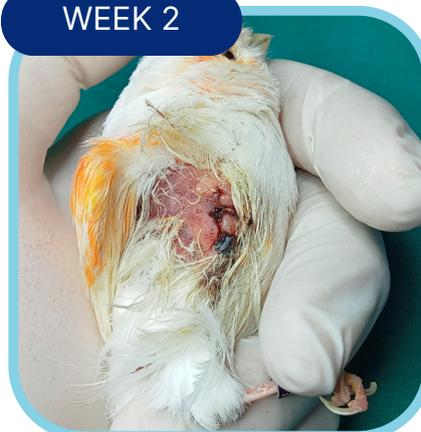

Vexoderm Gel+ is applied twice a day.

WEEK 3



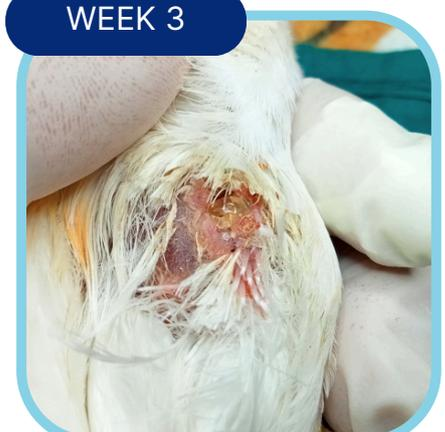

The wound is no longer noticeable, healing completed.



artinet



vexoderm