

CLINICAL EVIDENCE

LACERATED WOUND DUE TO TRAFFIC ACCIDENT

Vexoderm
Dressing
Gel+

1st Vexoderm

Clinical Cases Contest

Gilda

Cat. 6 years old.

Previous treatment

No previous pathologies.

Dott. Alessandro Negro, DVM

Vexoderm Line Treatment

Vexoderm Dressing is kept in place for 7 days.

Treatment continues with the application of Vexoderm Gel+ every 8 hours by the owner.

BEGINNING



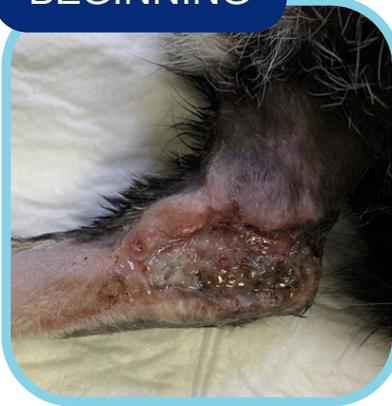

Chronic wound contaminated by rubbing.
Surgical debridement of the lesion is performed.



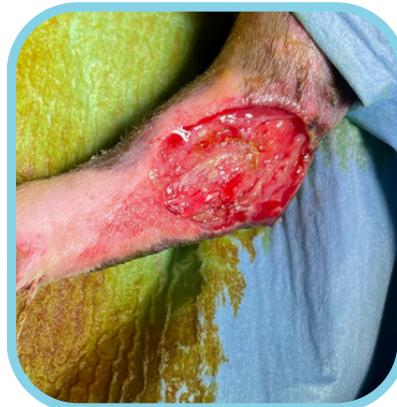

WEEK 0



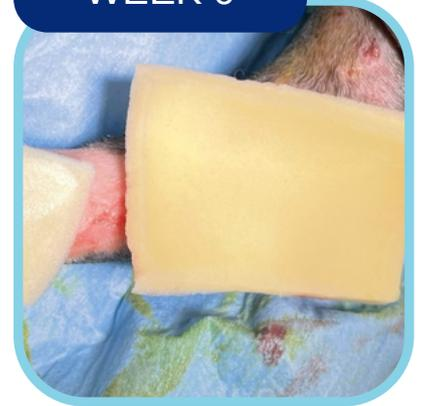

Application of Vexoderm Dressing.
Kept in place for 7 days.

WEEK 1



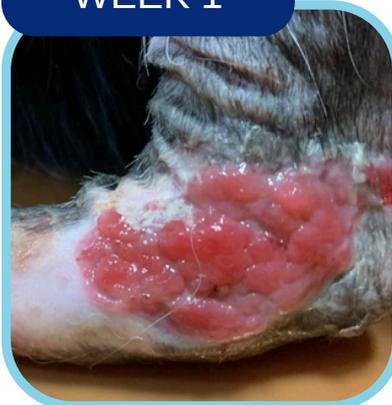

Application of Vexoderm Gel+ every 8 hours by the owner.

WEEK 2



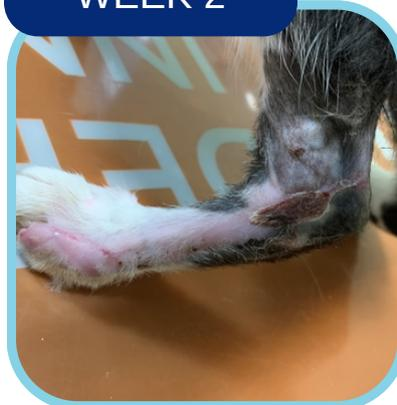

Contraction of the hock wound, which appears drier.

WEEK 3



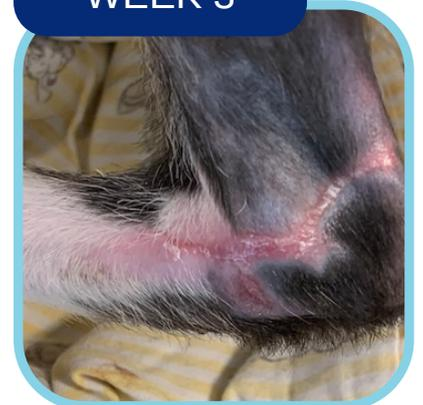

Complete healing.
Application of Vexoderm Gel+ every 8 hours by the owner continues to improve scar healing.



artinvet



vexoderm