

CLINICAL EVIDENCE

INJURY AFTER REMOVAL OF CYSTS

1st Vexoderm

Clinical Cases Contest

Ussellina

Canary red mosaic. 3 years old.

Previous treatment

Previous feather cyst removal surgery.

Dr. Salvatore Ronsisvalle, DMV GPCert(ExAP)

An abundant layer was applied 3 times a day for 2 weeks. After considerable reduction of the wound **Vexoderm Gel+** is applied twice a day until complete healing.

BEGINNING



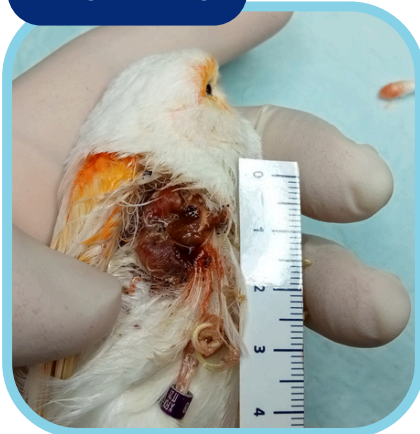

After the removal of abundant keratinous material, surgical curettage was performed, and the very dilated follicles were cleaned, with slight bleeding.

WEEK 1



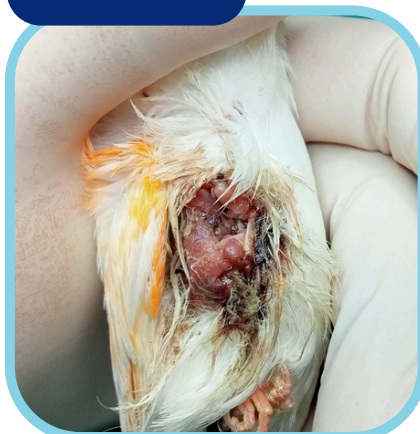

After cleaning, a light layer of **Vexoderm Gel+** is applied 3 times a day.

WEEK 1,5



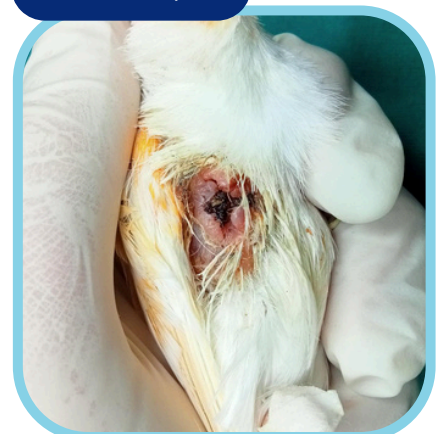

The wound appears reduced. After cleaning, a light layer of **Vexoderm Gel+** is applied 3 times a day.

WEEK 2



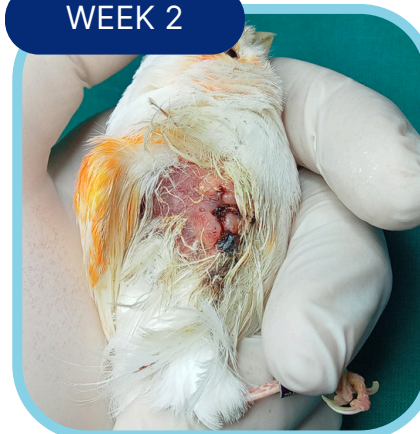

Vexoderm Gel+ is applied twice daily.

WEEK 3



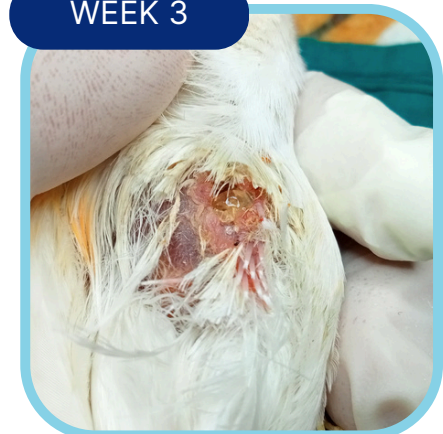

The wound is no longer noticeable, healing completed



artinet



vexoderm