

CLINICAL EVIDENCE

1st Vexoderm

VERY DEEP EROSIVE LESIONS OF TRAUMATIC ORIGIN

Clinical Cases Contest

Tarta

Turtle. 10 years old.

Previous treatment

No previous pathologies.

Dr.ssa Stefania Di Paco, DVM,

Dr.ssa Raffaella Gambirasio, DVM &

Dr.ssa Marzia Possenti, DVM

Treatment for 6 weeks with **Vexoderm**

Dressing and **Vexoderm Gel+**

BEGINNING



Both forelimbs had very deep and contaminated erosive lesions, with significant soft tissue loss and consequent exposure of forearm bone structures.

WEEK 2



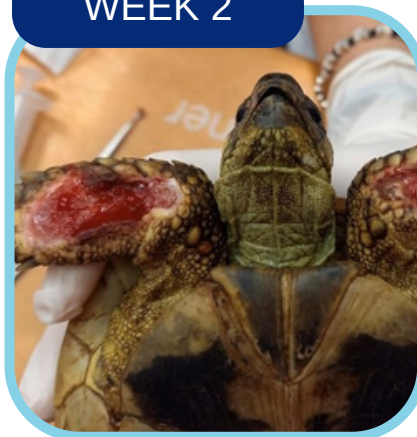

For the forelimbs, every 7 days the application of **Vexoderm Dressing**, is covered with greasy gauze, cotton wool, and a self-adhesive bandage.

For the tail, it was decided to use **Vexoderm Gel+**



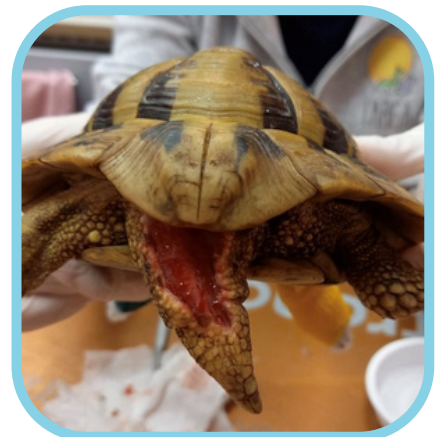

WEEK 6



The gradual and steady reconstruction of the different tissue layers achieved excellent wound healing.

Complete healing occurred with the application of **Vexoderm Gel+** on the forelimb wounds as well.



artinvet



vexoderm