

VEXODERM GEL+

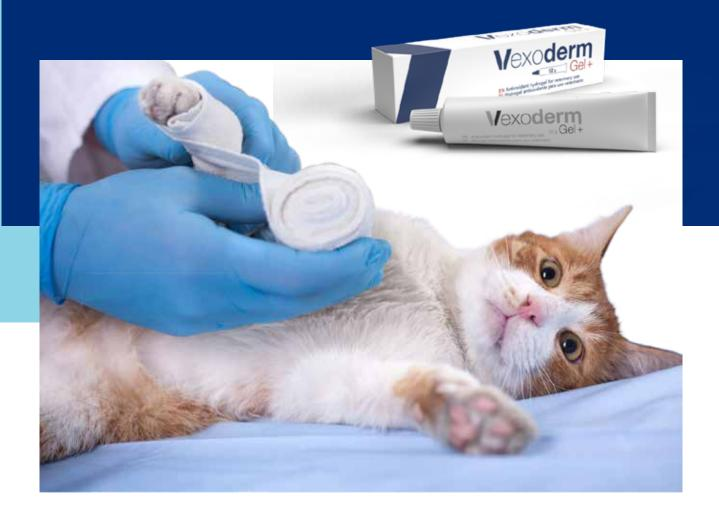

SKIN AND WOUND CARE PRODUCTS WITH ANTIOXIDANT AND REGENERATIVE PROPERTIES

WWW.VEXODERM.COM

CLINICAL EVIDENCE Vexoderm Gel+ in Exotic Animals



BITE WOUND

Turtle. 4 years old. Rat bite wound. Previous treatment None.

Vexoderm Gel+ treatment

Kept in terrarium with paper as substrate. Warm baths in the morning and in the evening. Vexoderm Gel+ every 12h after removal of necrotic tissue.

Dott.ssa Valentina Casu - DVM, MSc Doria Valentina Veterinary Ambulatory. Italy.

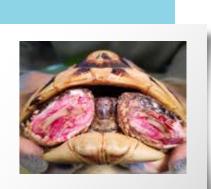

BEGINNING



WEEK 1



```
WEEK 2
```







WEEK 6



WEEK 7



CLEAN CUT

Dog, female. 5 years old. Clean cut by rubbing against a cutting surface.

Previous treatment

None.

Vexoderm Gel+ treatment Treatment applied by the owner once

a day. Covered to prevent licking.

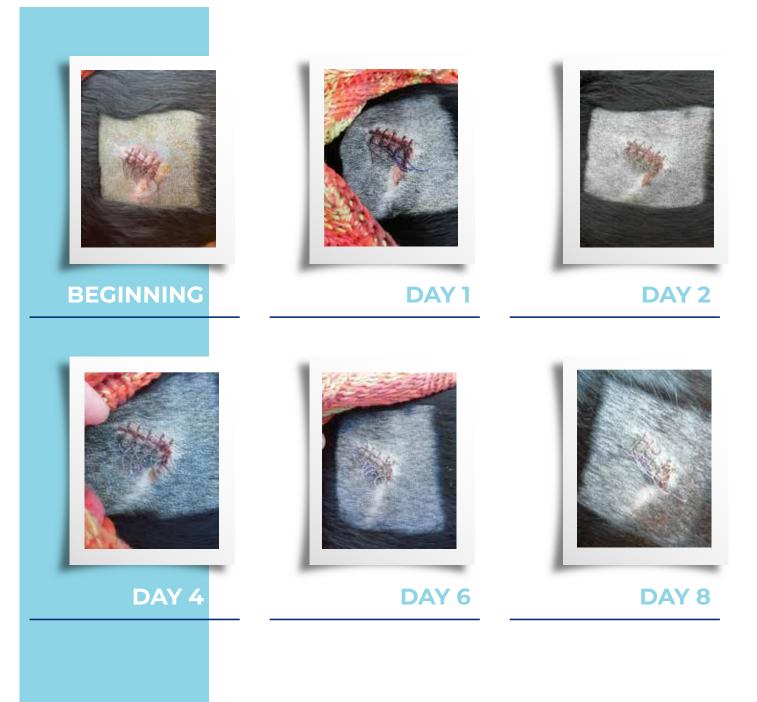



LEG WOUND

Dog. Leg wound. Previous treatment None. Vexoderm Gel+ treatment Application of Vexoderm Gel+ every day.

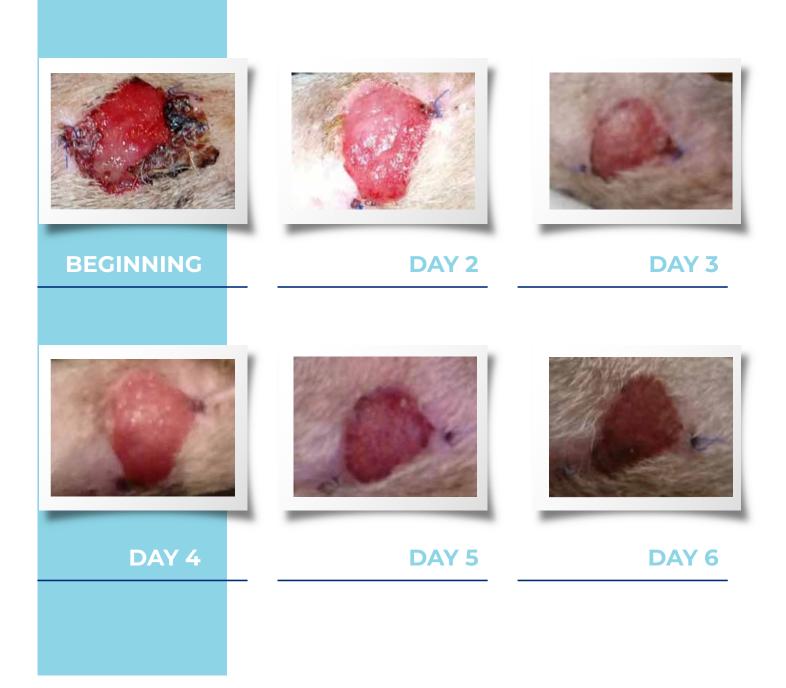



NECK CUT BY ROPE

Dog, male. 4 years old. Neck cut by rope. Previous treatment

None.

Vexoderm Gel+ treatment

The area is shaved, cleaned and debrided. Application of Vexoderm Gel+ every 12h after deep cleaning with chlorhexidine. Wounds are not covered with any type of bandage. No secondary dressings are applied.

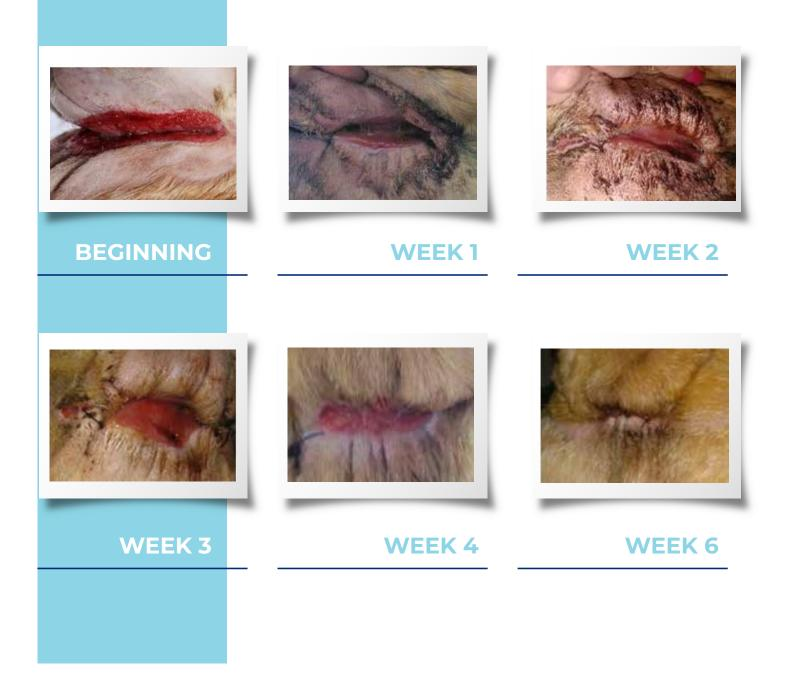



POST-SURGICAL WOUND

Dog, male. Andalusian Podenco. 2 years old.

Traumatic injury. Post-surgical suture. Very mild infection. Low exudation. Exposed subcutaneous tissues.

Previous treatment

None.

Vexoderm Gel+ treatment

Vexoderm Gel+ application every 12 hours without covering. Review after 5 and 10 days.

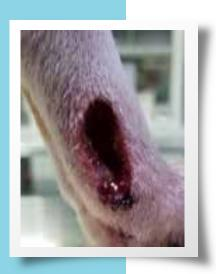

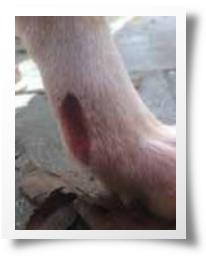

BEGINNING

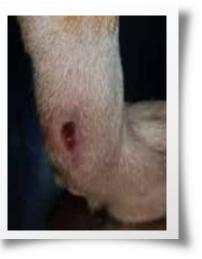

WEEK 2

WEEK 1



PENIS NECROSIS

Dog, male. 4 years old.

Paraplegic patient. Necrosis of unknown origin, possibly traumatic.

Previous treatment

Very deep cleaning with shaving of the entire affected area.

Vexoderm Gel+ treatment

Application of Vexoderm Gel+ several times a day after each urination.

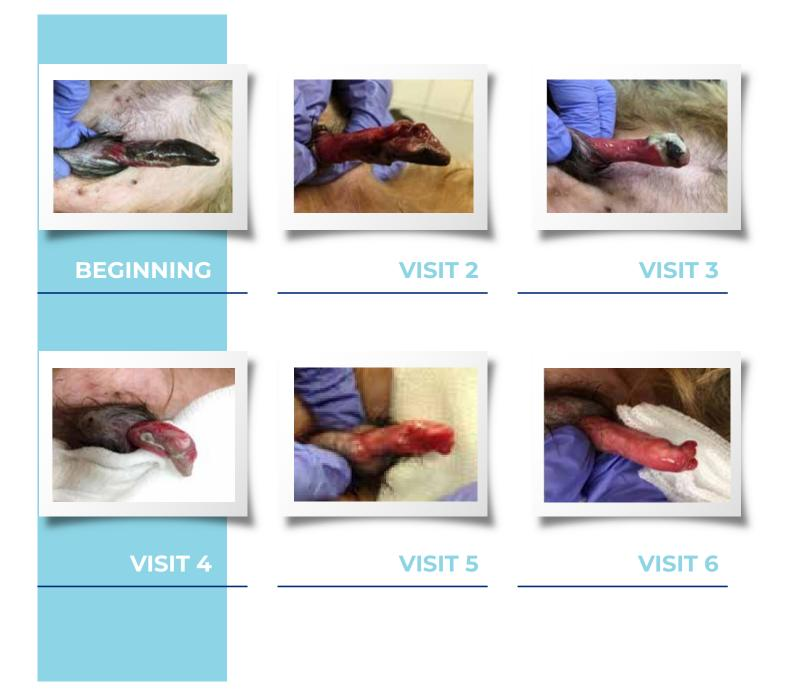



ABRASION

Dog, male. Spanish Water Dog. 3 years old.

Abrasion on the paw pads due to possible contact with hot asphalt.

Previous treatment

None.

Vexoderm Gel+ treatment

Application of Vexoderm Gel+ by the owner once a day at night and covered for protection. After two days of treatment, the owner observes improvements in colour and touch.



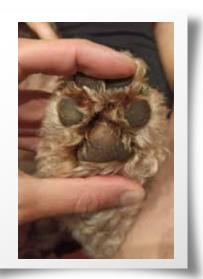

BEGINNING









INFLAMMATORY REACTION

Dog, female. 8 years old. Inflammatory reaction that does not respond to usual treatment.

Previous treatment Usual treatments.

Vexoderm Gel+ treatment

Application of Vexoderm Gel+ by the owner directly 2-3 times a day and covered to prevent licking.

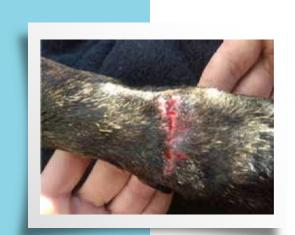

BEGINNING

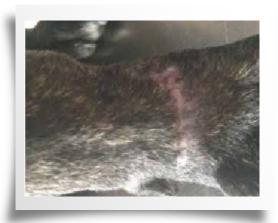

WEEK 2

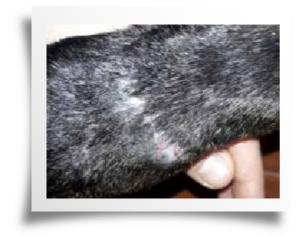

WEEK 3



POST-SURGICAL WOUND

Dog. Catalan Sheepdog.

A nodule was removed and the dog took out the staple.

Previous treatment

Healing creams without positive results.

Vexoderm Gel+ treatment

From day one radical change in the wound was observed. The wound was quickly filled with granulation tissue and closed well.

